2-3 ● ほね きんにく  
骨 筋肉



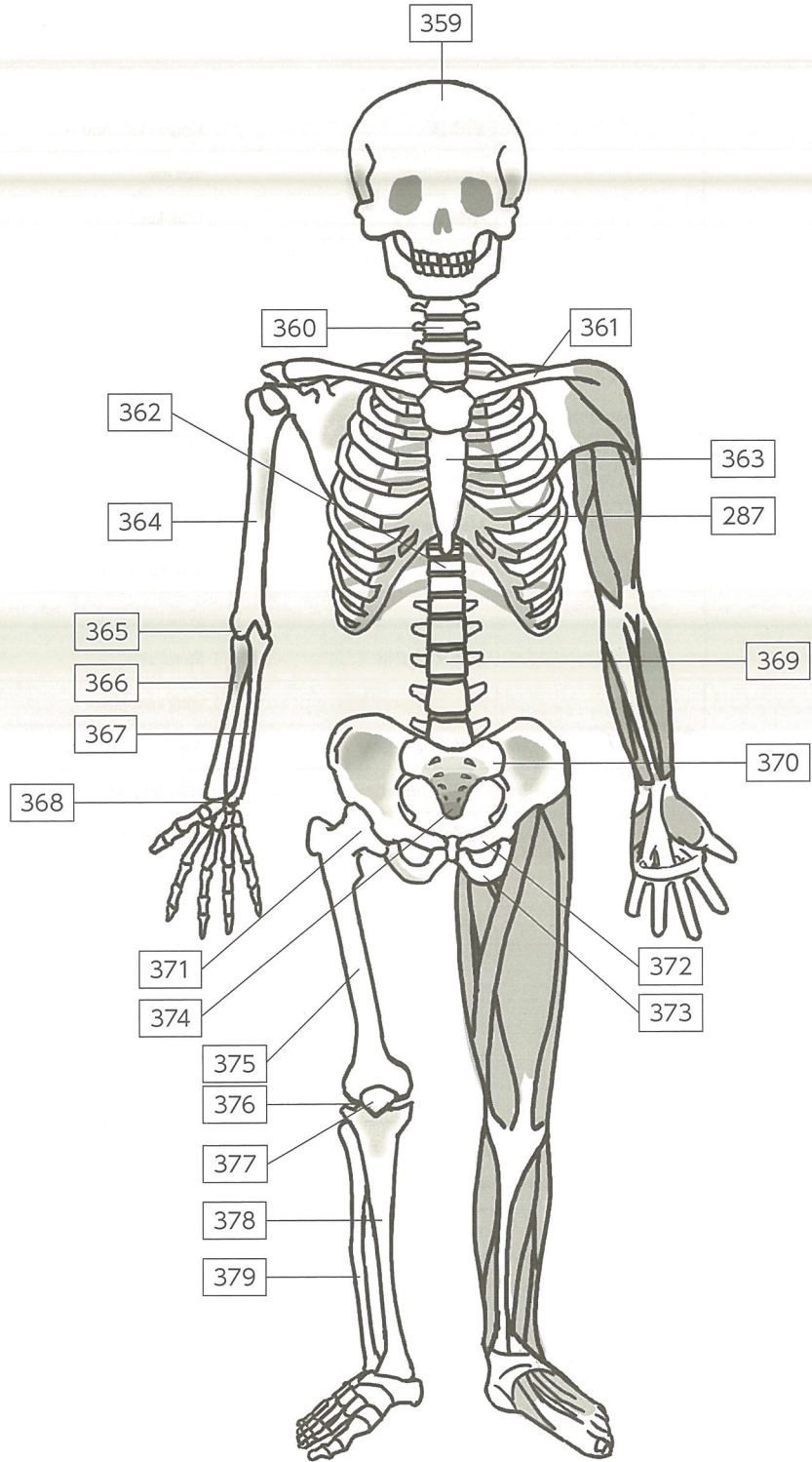

359	頭蓋骨	ずがいこつ どうがいこつ	Skull, cranium 頭蓋骨	xương sọ Tulang tengkorak
360	頸椎	けいつい	Cervical spine 頸椎	đốt sống cổ Cervical; Tulang belakang leher
361	鎖骨	さこつ	Clavicle, clavica 鎖骨	xương đòn Klavikula, Tulang selangka
362	胸椎	きょうつい	Thoracic spine, thoracic vertebrae 胸椎	đốt sống ngực Thoraks; Tulang punggung thoraks
363	胸骨	きょうこつ	Breastbone, sternum 胸骨	xương ức Sternum; Tulang dada
287 Part 2-2	肋骨	ろっこつ	Rib 肋骨	xương sườn Tulang rusuk
364	上腕骨	じょうわんこつ	Humerus 肱骨	xương cánh tay Tulang humerus
365	肘関節	ちゅうかんせつ	Elbow joint, cubital joint 肘关节	khớp khuỷu tay Sendi siku
366	橈骨	どうこつ	Radius, radial bone 橈骨	xương quay Tulang radius
367	尺骨	しゃっこつ	Ulna 尺骨	xương trụ Tulang ulna
368	橈骨手根関節	どうこつしゅこんかんせつ	Wrist joint, radiocarpal joint 橈腕关节	khớp cổ tay Sendi radiokarpus; Sendi pergelangan tangan
369	腰椎	ようつい	Lumbar spine, lumbar vertebra 腰椎	đốt sống lưng Tulang punggung lumbal
370	仙骨	せんこつ	Sacrum, sacrum bone 骶骨	xương cụt Tulang sakrum
371	股関節	こかんせつ	Hip joint 股关节	khớp háng Sendi panggul
372	恥骨	ちこつ	Pubis, pubic bone 耻骨	xương mu Tulang pubis; Tulang kemaluan
373	坐骨	ざこつ	Ischium 坐骨	xương ngồi Ischium; Tulang duduk
374	尾骨	びこつ	Coccyx, tailbone 尾骨	xương cụt Tulang tungging; Tulang ekor
375	大腿骨	だいたいこつ	Femur, thigh bone 股骨	xương đùi Tulang femur; Tulang paha

376	膝関節	しつかんせつ	Knee joint 膝関節	khớp gối Sendi lutut
377	膝蓋骨	しつがいこつ	Kneecap, patella 膝蓋骨	xương bánh chè Tulang patela; Tulang lutut
378	脛骨	けいこつ	Shin-bone, tibia 脛骨	xương chày Tulang tibia
379	腓骨	ひこつ	Calf-bone, fibula 腓骨	xương mác Tulang fibula

380	関節	かんせつ	Joint 关节	khớp Sendi
381	筋肉	きんにく	Muscle 肌肉	cơ Otot
382	アキレス腱	あきれすけん	Achilles tendon 跟腱	gân gót Otot akiles; Urat akiles